

Dermatofibroma: Signs, [High-Intensity Focused Ultrasound by Lipo Freeze 2U Leeds](#) Causes, & Treatment

Sometimes, if the diagnosis is not particular, a part of the sore may be eliminated for tissue analysis (biopsy).

Dermatofibroma is a little, rounded nodule that might appear brownish, red or purple in shade. Normally, the growth looks reddish at first yet adjustments to brownish. Also called a shallow benign coarse histiocytoma, a dermatofibroma commonly is defined by clients as a tough mole. Formed like a dome, they can be dark brownish or a lot more gently pigmented shades such as pink or red, which is what creates them to be misinterpreted for various other typical skin conditions. A dermatofibroma is an usual noncancerous (benign) development that typically establishes on the legs and arms. They normally generate no signs and symptoms, although a common complaint by females is that they nick these developments while cutting their legs. An additional technique of dermatofibroma elimination is excision surgical treatment. This is normally done with local anesthetic as an outpatient procedure. Since the growth is deeper than it might appear, the elimination will certainly leave a scar. By following a doctor's directions on how to look after the location post-surgery, the extent of scarring might be restricted. This is typically seen in the context of autoimmune condition or other immune disorders.

Dermatofibromas are solitary growths of the skin It is normally located over the lower legs or an additional extremity, and occurs most generally in middle-aged individuals. Skin tags are little developments of skin with a bulge at the end. They generally create in position where your skin scrubs together, like your neck, armpits, or groin.

After Excision

You may just wish to consider complete surgical elimination if you experience problematic signs. That said, no online post can replace an in-person clinical analysis. If you have any skin growth that is brand-new, transforming, unpleasant, or unusual, speak to a physician. Early evaluation is especially important for anything that could potentially be serious or life threatening. Nevertheless, it is very important not to self-diagnose any type of brand-new skin growth. Some rare skin cancers cells can look comparable in onset.

Number Of Sores

- For those who decide to have a dermatofibroma removed, there are several methods this can be done consisting of cryosurgery.
- Generally this occurs after there has actually been minor trauma to the skin such as a pest bite, abrasion, or a prick to the skin.
- A dermatofibroma is safe and hardly ever triggers any symptoms.
- These, along with weight reduction, evening sweats, fever, or exhaustion, may be indicators of cancer.
- Usage sunscreen on the treated location (and all over!) as the sun can aggravate the appearance of the scar.

DF is an usual benign skin lesion that is normally asymptomatic but can present with scientific and histological indications. Although the precise cause of DF continues to be debated, evidence recommends that elements like regional trauma and inflammatory feedbacks contribute in its beginning. The presence of numerous variations makes complex diagnosis and highlights the relevance of histological confirmation to set apart DF from deadly mimickers. Although typical DFs are conveniently determined both scientifically and histologically, the visibility of versions can make complex medical diagnosis and may call for biopsy confirmation. A dermatofibroma, likewise referred to as a benign coarse histiocytoma, is an usual, benign, and scar-like nodule. They usually show up on the legs and have a higher occurrence in ladies. Our professional dermatologists give thoughtful, detailed look after all your medical, surgical, and cosmetic dermatological demands in the south eastern Virginia location. Dr.

Hudson is just one of the best, most kind medical professionals I have actually ever before fulfilled! He clarifies points unbelievably well, exceptionally educated, and very easy to speak to.

Will a dermatofibroma vanish by itself?

Dermatofibromas commonly do not disappear on their own. They have a tendency to continue for many years and may also last a lifetime. Nevertheless, they generally do not create any health issue and often do not need therapy unless they're troublesome.

Totally Free Healthbeat Signup

Aneurysmal fibrous histiocytoma looks like a bluish-brown arm or leg nodule, occasionally proliferating due to hemorrhage right into the lump. The epithelioid histiocytoma is a little extra typical in men, and seems a red polypoid development on a limb, resembling a pyogenic granuloma oftentimes. In some individuals, a background of neighborhood trauma is present, generally small, such as an insect bite. Some individuals opt to have them removed for cosmetic reasons as they will certainly not go away by themselves. Beware if a product claims to eliminate numerous different sore types (moles, skin tags, protuberances, dermatofibromas) with one tube. Those are biologically different problems, and "one-size-fits-all" services are seldom reliable. You might likewise see individuals searching for dermafibroma online.



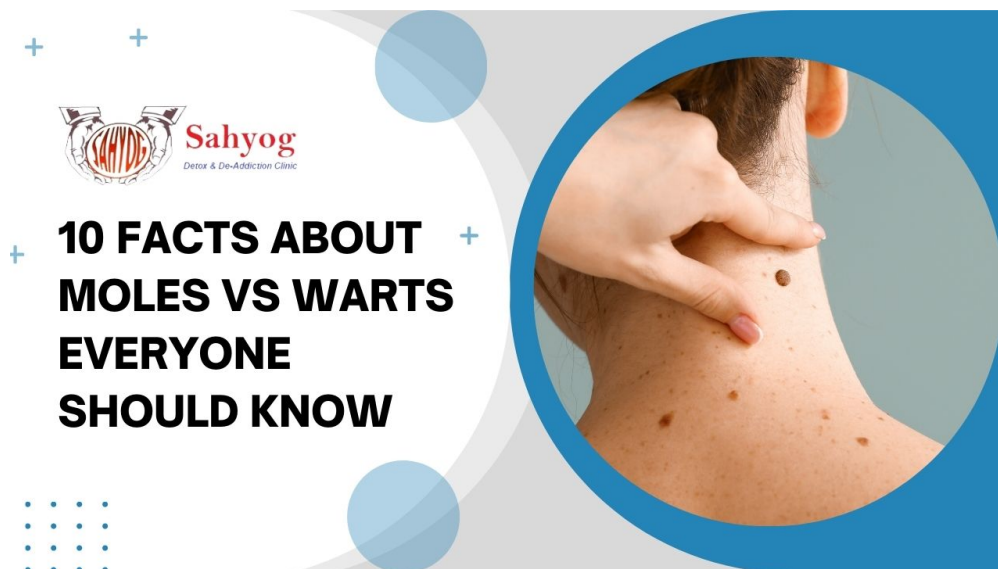

The graphic features a white background with blue decorative elements, including plus signs and a grid of dots. On the left, the text "10 FACTS ABOUT MOLES VS WARTS EVERYONE SHOULD KNOW" is displayed in bold black font. Above this text is the logo for "Sahyog Deterox & De-Addiction Clinic", which includes a circular emblem with a crown and the word "Sahyog" in red. To the right of the text is a circular inset image showing a person's neck with a hand pointing to a mole.



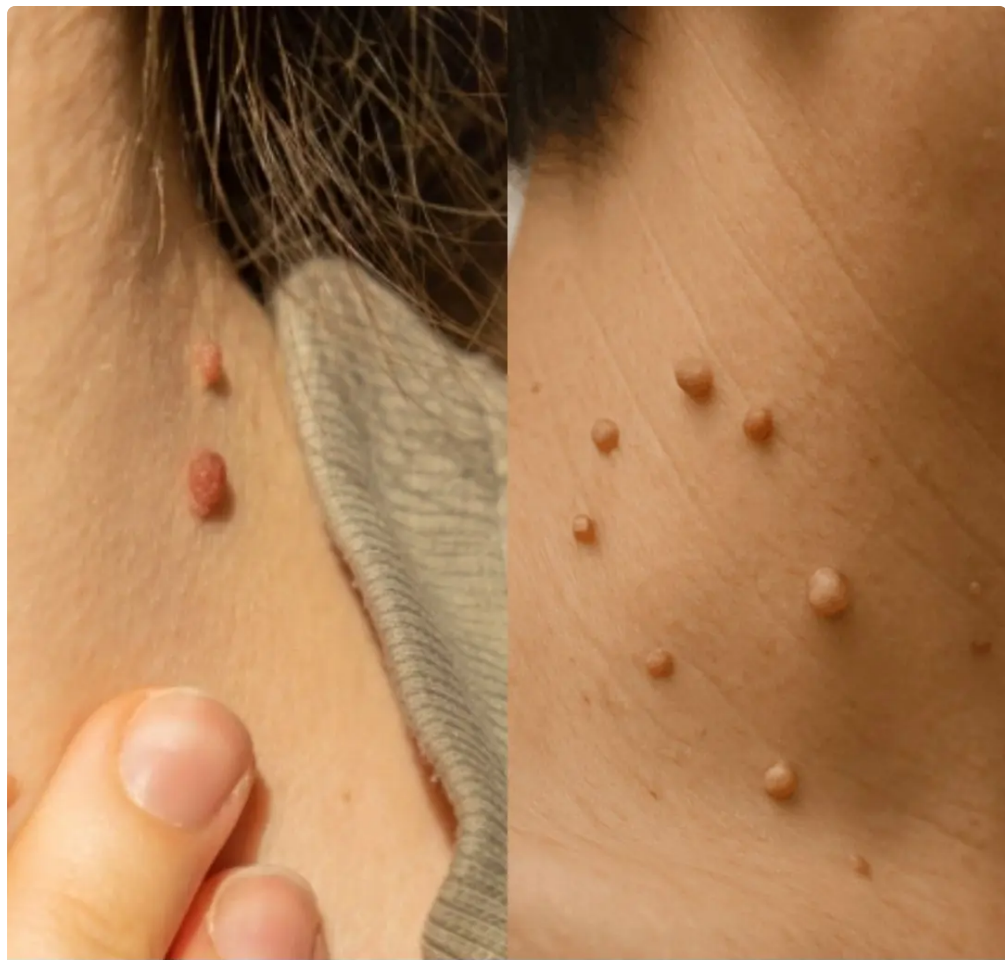

**Why do i get skin tags on my neck
or armpits - and how can i get rid of
them? Experts explain**